

CLINICAL SCENARIO OF NON HEALING ULCER IN MANDIBLE

Dr. A. Selvam

Senior Assistant Professor, Department of Dental Surgery, Government Theni Medical College, Theni, Tamilnadu.

ABSTRACT

Osteomyelitis is a localized destruction and inflammation of bone that occurs frequently in immunocompromised patients. Osteomyelitis in the jaws is commonly associated with odontogenic infections, dental extraction and fractures. In this case report, we discuss a non healing ulcer in the mandible of a female patient after the extraction of a tooth.

KEYWORDS: *Osteomyelitis, Sequestrum*

Article History

Received: 02 Dec 2024 | Revised: 07 Dec 2024 | Accepted: 12 Dec 2024

INTRODUCTION

Apposition of new bone before necrosis and destruction of bone occurs due to infectious conditions which might be a result of inflammation of bone and bone marrow. They are frequently associated with immunocompromised patients^{1,2,3}. Here a clinical scenario of a non healing ulcer in relation to the mandible has been reported.

CASE REPORT

A geriatric female of 75 years of age came with discomfort on the left side of her face. After a few days, the patient experienced excruciating pain in relation to the extraction socket region. After two weeks of extraction, discomfort led to the formation of swelling which gradually increased in size. The patient underwent extraction of the mandibular second molar before one month. Medical complaints accounted for diabetes mellitus and hypertension for which the patient took medication for 21 years. Extraoral findings included swelling on the face localising on the left side which was tender on palpation, soft consistency, warmth and a measurement of about 2x3 cm (Figure 1). Necrosis of the gingiva, alveolar mucosa and sequestrum were observed intraorally in relation to the submandibular region of the left side. Gingival bleeding followed by oedema, and erythema features were observed (Figure 2). The presence of maxillary and mandibular anterior teeth was seen along with chronic periodontitis with grade II mobility. Orthopantomograph depicted generalised necrosis of bone localising in the mandible on the involved side (Figure 3). Increased C reactive protein and albumin levels were noted in urine. This non healing ulcer reminded of osteomyelitis. Antibiotic therapy was followed first followed by incision and drainage. Curettage and irrigation were preferred in the removal of exposed bone. After follow-up for 10 days, nil postoperative complications were seen.

DISCUSSION

The oral microbiome serves as an important source of infection in immunocompromised patients via saliva and plaque³.

Classification

Pathogenesis and etiology play an important role in the Zurich classification system which is as follows,

- Acute
- Secondary chronic
- Primary chronic

Sequestration, fistula and suppuration might result in acute and secondary types. Etiology targets odontogenic infection, periodontitis, pulpal infection, fractures, extraction and foreign bodies resulting in the appearance of clinical symptoms within 4 weeks. Nonsuppurative nature accounts for primary chronic osteomyelitis^{4,5}. Sui classification system depends on the suppuration, etiology, radiology, histopathology, antibiotic therapy, prognosis and complications. Osteomyelitis of bacterial nature is suppurative and intraosseous, which can be either acute or chronic, with species of *Peptostreptococcus*, *Pseudomonas* and *Staphylococcus*. SAPHO syndrome constitutes of *Peptostreptococcus*, *Actinomyces* and *Propionibacterium* species. Suppurative osteomyelitis can be classified into periostitic osteomyelitis, tuberculous osteomyelitis and sclerosing osteomyelitis which is of focal and diffuse. Antibiotic therapy plays a positive role in the suppurative type whereas a negative role in the non-suppurative type⁷.

ETIOPATHOGENESIS

Streptococcus and *Staphylococcus* are primary microbes in the causative etiology. The spread of infection via the medullary cavity occurs and extends up to the haversian system and periosteum, which might be with a vascular counterpart or without a vascular counterpart.^{8,9,10} The Secondary role of trauma and surgery is seen in osteomyelitis without vascular counterpart via direct inoculation or extension to the bone. Diabetic foot infections are a classical example of osteomyelitis with vascular counterpart^{11,12,13}. Medically compromised conditions such as sickle cell anaemia, intravenous drug abuse, alcohol, tobacco, Acquired Immune Deficiency Syndrome and malignancy exhibit osteomyelitis¹⁴. Recent trends include the occurrence of polymorphonuclear cells in infected implant cases, invasion of cortical bone submicron channels by *Staphylococcus aureus* and immune cell recruitment with osteocyte involvement¹⁰.

Clinical examination includes pus discharge, limited mouth opening, lip paresthesia, pathological fractures and hypoesthesia of the inferior alveolar nerve, febrile, pain, swelling, erythema and fistula^{15,17}. Radiologically, orthopantomogram depicts sclerosis in relation to the maxilla and mandible, osteoclasia and an increase in lamina dura thickness. Periosoteal reaction, periosteal elevation and well circumscribed bony radiolucency are seen in acute osteomyelitis^{18,19,20,21}.

Histopathological Features

Acute inflammatory cell infiltrate, >5 polymorphonuclear cells x400 magnification, fibrin exudate, and fragmented trabeculae are seen in acute osteomyelitis whereas in chronic cases, macrophages, plasma cells, lymphocytes, neutrophilic granulocytes, fibrosed medullary spaces and osteoblasts^{22,23,24,25,26}. Laboratory diagnostic features include increased leukocytes. Staining includes Gram - Ziehl Neelsen²⁷.

Management

The management sector includes antibiotic therapy, incision-drainage, resection of the jaw, sequestrectomy, decortication, hyperbaric oxygen therapy and saucerization leading to an improved quality of life for the patients^{28,29,30,31}.

CONCLUSIONS

Microbial infection such as osteomyelitis is of utmost importance which may occur with and without vascular compartments thereby affecting the quality of life of the patient. Advanced research pertaining to diagnosis, investigations and treatment segments is to be done for better patient outcomes and survival.

REFERENCES

1. Birt MC, Anderson DW, Bruce Toby E, Wang J. Osteomyelitis: Recent advances in pathophysiology and therapeutic strategies. *J Orthop.* 2016;14(1):45-52.
2. Rosenberg A.E. Bones, joints, and soft-tissue tumors. In: Kumar V., Abbas A.K., Fausto N., Aster J.C., editors. *Robbins and Cotran Pathologic Basis of Disease.* 8th ed. Philadelphia Saunders Elsevier; 2010. pp. 1205–1256.
3. Jung J, Kim S, Park JS, et al. Treatment of life-threatening acute osteomyelitis of the jaw during chemotherapy: a case report. *J Dent Anesth Pain Med.* 2020;20(4):251-259.
4. Baltensperger M., Eyrich G. Osteomyelitis of the Jaws: Definition and Classification. In: Baltensperger M., Eyrich G. (eds) *Osteomyelitis of the Jaws.* Springer, Berlin, Heidelberg. 2009.
5. Marx RE. Chronic osteomyelitis of the jaws. *Oral Maxillofac Surg Clin North Am.* 1991;3:367–381.
6. Suei, Y., Taguchi, A., & Tanimoto, K. Diagnosis and classification of mandibular osteomyelitis. *Oral Surgery, Oral Medicine, Oral Pathology, Oral Radiology, and Endodontology.* 2005; 100(2), 207–214.
7. Rajendran, R & Sundharam, Sivapatha. *Shafer's Text Book of Oral Pathology.* 6th ed. 2006.
8. Hatzenbuehler J, Pulling TJ. Diagnosis and management of osteomyelitis. *Am Fam Physician.* 2011 Nov 1;84(9):1027-33.
9. Tong S.Y., Davis J.S., Eichenberger E., Holland T.L., Fowler Jr., V.G. *Staphylococcus aureus* infections: epidemiology, pathophysiology, clinical manifestations, and management. *Clin Microbiol Rev.* 2015; 28: 603-661.
10. Hofstee MI, Muthukrishnan G, Atkins GJ, Riool M, Thompson K, Morgenstern M, Stoddart MJ, Richards RG, Zaat SAJ, Moriarty TF. Current Concepts of Osteomyelitis: From Pathologic Mechanisms to Advanced Research Methods. *Am J Pathol.* 2020 Jun;190(6):1151-1163.
11. Fritz JM, McDonald JR. Osteomyelitis: approach to diagnosis and treatment. *Phys Sportsmed.* 2008;36(1):nihpa116823.
12. Thakolkaran N, Shetty AK. Acute Hematogenous Osteomyelitis in Children. *Ochsner J.* 2019;19(2):116-122.
13. Jaramillo D, Dormans JP, Delgado J, Laor T, St Geme JW 3rd. Hematogenous Osteomyelitis in Infants and Children: Imaging of a Changing Disease. *Radiology.* 2017 Jun;283(3):629-643.

14. Neville, B.W., Damm, D.D., Allen, C.M. and Chi, A.C. *Oral & Maxillofacial Pathology. 4th Edition, WB Saunders, Elsevier, Missouri.2016.*
15. McNally M, Nagarajah K. *Osteomyelitis. Orthop Traumatol. 2010; 24: 416-429.*
16. Mehra H, Gupta S, Gupta H, Sinha V, Singh J. *Chronic suppurative osteomyelitis of mandible: a case report. Craniomaxillofac Trauma Reconstr. 2013;6(3):197-200.*
17. Thygesen, Torben & gudmundsson, thomas & torkov, peter. *Diagnosis and treatment of osteomyelitis of the jaw: – a systematic review of the literature. Journal of dentistry and oral disorders.2017; 3. 1066, 1-12.*
18. Marc MB, Gerold KHE. *Osteomyelitis of the jaws. Heidelberg, Springer-Verlag2009; 5-6,59–63,75,146–75,149.*
19. Park, M.S., Eo, M.Y., Myoung, H. et al. *Early diagnosis of jaw osteomyelitis by easy digitalized panoramic analysis. Maxillofac Plast Reconstr Surg.2019; 41, 6.*
20. Manaster BJ. *Musculoskeletal Imaging: The Requisites, 3rd ed. Philadelphia, PA: Mosby Elsevier, 2007:545-64.*
21. Lee YJ, Sadigh S, Mankad K, Kapse N, Rajeswaran G. *The imaging of osteomyelitis. Quant Imaging Med Surg. 2016;6(2):184-198.*
22. Tiemann A, Hofmann GO, Krukemeyer MG, Krenn V, Langwald S. *Histopathological Osteomyelitis Evaluation Score (HOES) - an innovative approach to histopathological diagnostics and scoring of osteomyelitis. GMS Interdiscip Plast Reconstr Surg DGPW. 2014;3:Doc08.*
23. Amelia B. Sybenga, Daniel C. Jupiter, V.O. Speights, Arundhati Rao. *Diagnosing Osteomyelitis: A Histology Guide for Pathologists. The Journal of Foot and Ankle Surgery.2020; Volume 59, Issue 1, Pages 75-85.*
24. Bruder E., Jundt G., Eyrich G. *Pathology of Osteomyelitis. In: Baltensperger M., Eyrich G. (eds) Osteomyelitis of the Jaws. Springer, Berlin, Heidelberg.2009.*
25. Sybenga, Amelia & Jupiter, Daniel & Speights, V.O. & Rao, Arundhati. *Diagnosing Osteomyelitis: A Histology Guide for Pathologists. The Journal of Foot and Ankle Surgery. 2019;59.*
26. Tiemann A, Hofmann G.O, Krukemeyer M.G, Krenn V, Langwald S. *Histopathological Osteomyelitis Evaluation Score (HOES): an innovative approach to histopathological diagnostics and scoring of osteomyelitis. GMS Interdiscip Plast Reconstr Surg DGPW. 2014; 3: 1-12.*
27. Govaert G.A.M, Kuehl R, Atkins B.L, Trampuz A, Morgenstern M, Obremsky W.T, Verhofstad M.H.J, McNally M.A, Metsemakers W.J. *Diagnosing fracture-related infection: current concepts and recommendations. J Orthop Trauma. 2020; 34: 8-17.*
28. Nezafati S, Ghavimi MA, Yavari AS. *Localized osteomyelitis of the mandible secondary to dental treatment: report of a case. J Dent Res Dent Clin Dent Prospects. 2009;3(2):67-69.*
29. Eduardo Pereira Guimarães, Fernanda Rafaelly de Oliveira Pedreira, Bruno Correia Jham, Marina Lara de Carli, Alessandro Antônio Costa Pereira, João Adolfo Costa Hanemann. *"Clinical Management of Suppurative Osteomyelitis, Bisphosphonate-Related Osteonecrosis, and Osteoradionecrosis: Report of Three Cases and Review of the Literature", Case Reports in Dentistry, vol. 2013.*

30. Ebenezer V, Balakrishnan, Swarnapriya. Treatment modalities in management of osteomyelitis of the jaws - A review. *Indian Journal of Multidisciplinary Dentistry*. 2012;3(1): 622-626.
31. Schmutz J. Osteomyelitis Therapy – Hyperbaric Oxygen as an Adjunct in Treatment of Osteomyelitis of the Jaws. In: Baltensperger M., Eyrich G. (eds) *Osteomyelitis of the Jaws*. Springer, Berlin, Heidelberg. 2009.



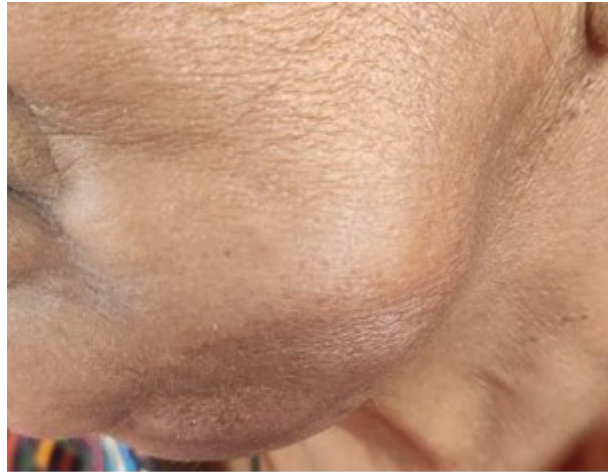

Figure 1: Clinical Appearance



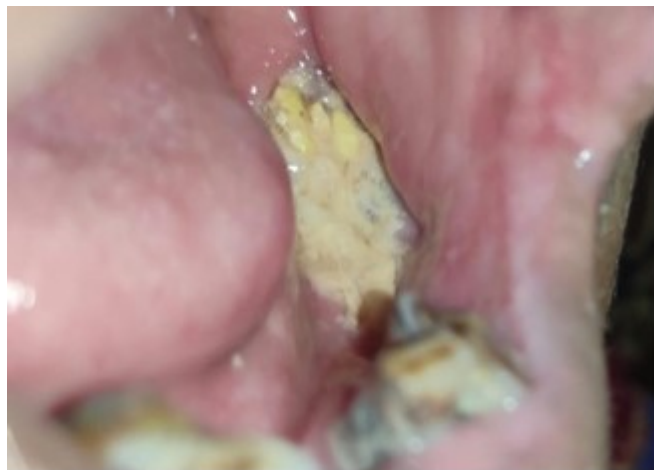

Figure 2: Dead and Exposed Bone

